Human Body:

Organization and Directional Terms

Anatomical planes



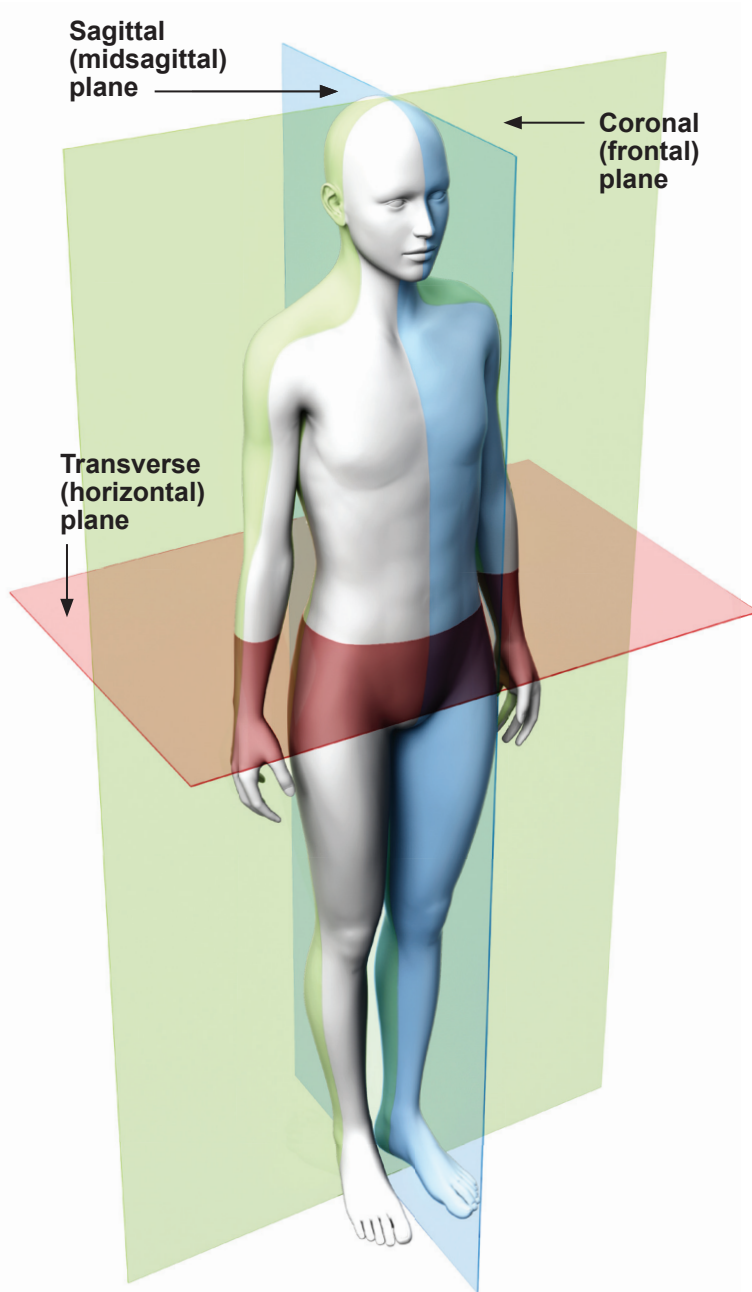

Anatomical directions



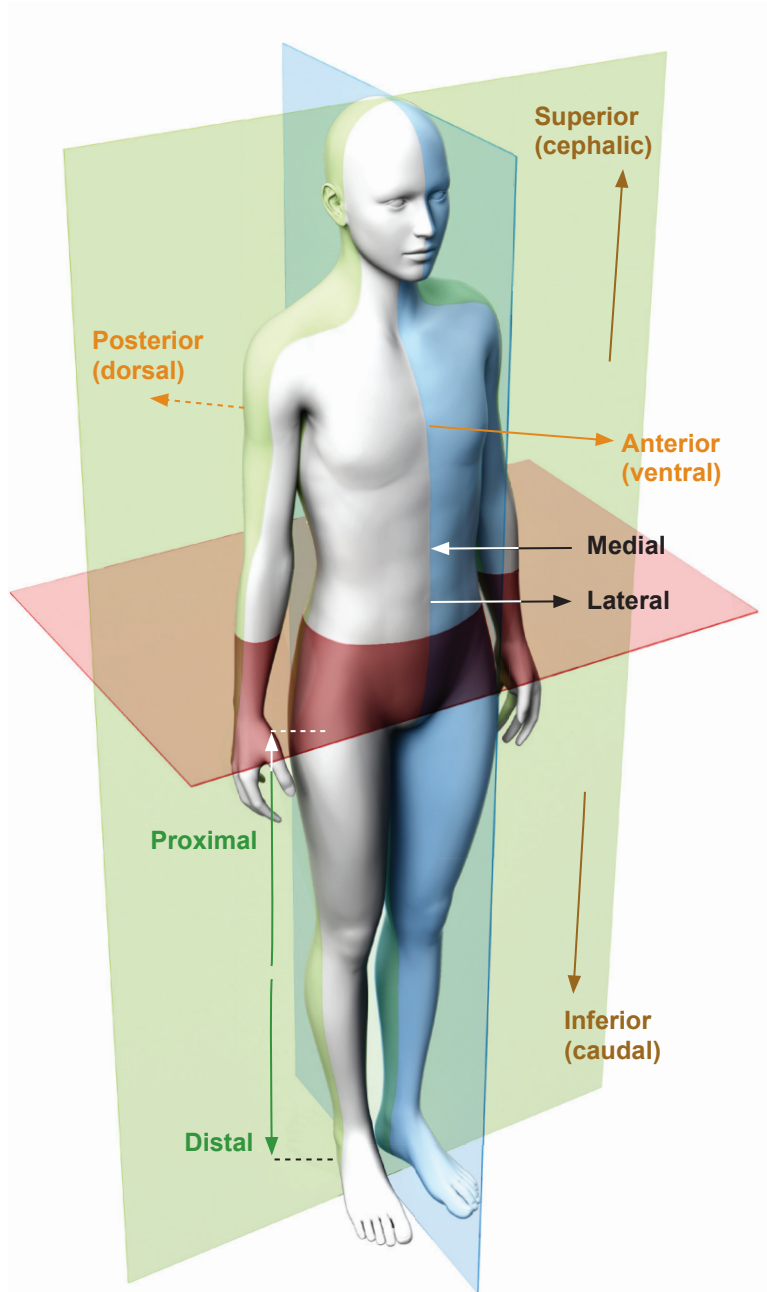

Ventral body cavity



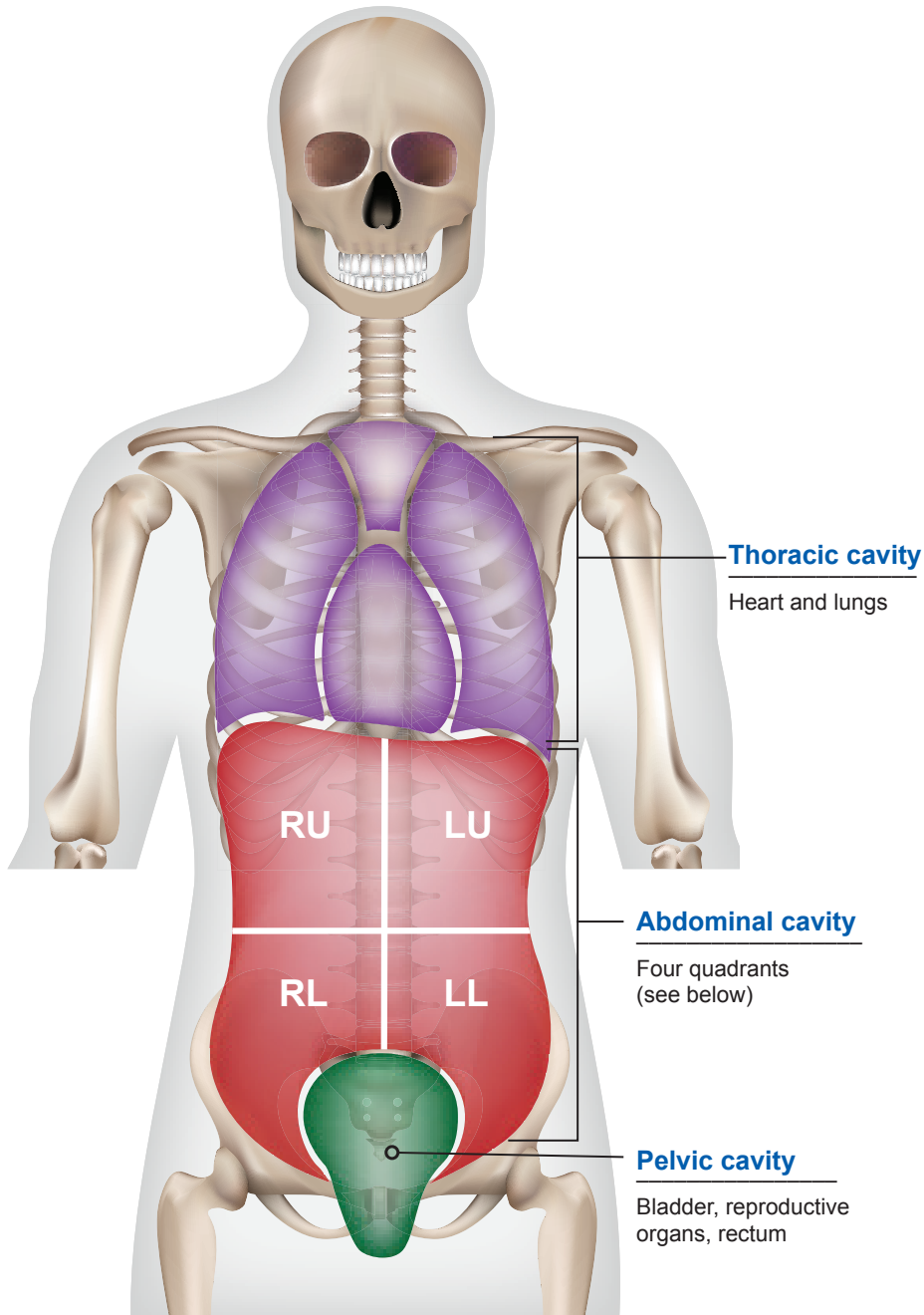

Dorsal body cavity



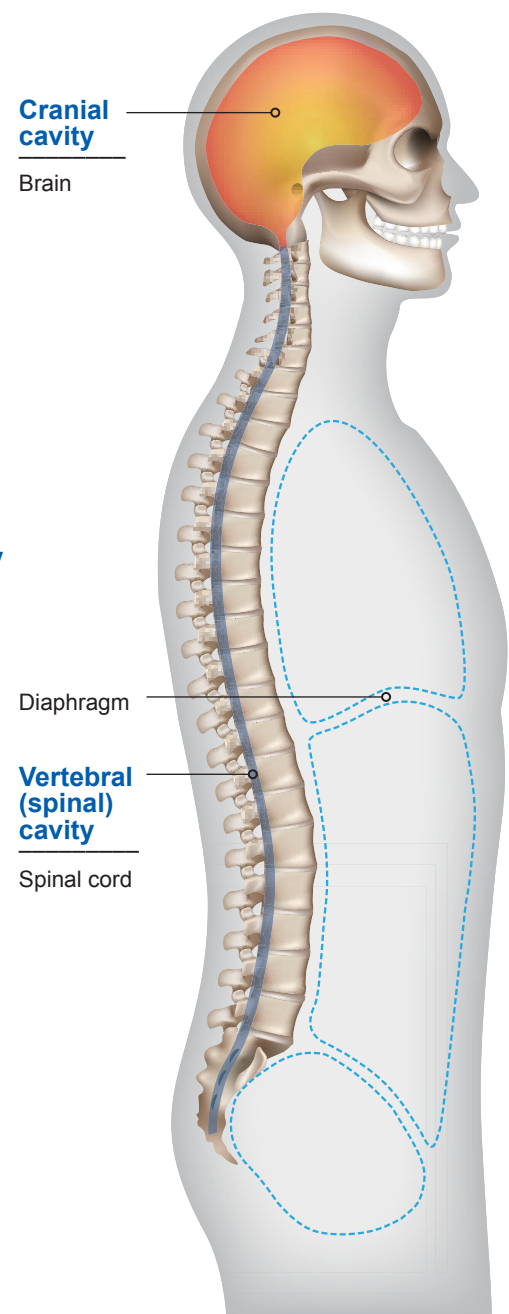

Abdominal cavity quadrants include:

Right upper (RU)

Duodenum, pancreas, stomach, right kidney, right adrenal gland, liver, gallbladder, portions of small and large intestines.

Right lower (RL)

Appendix, right ureter, right reproductive organs, portions of small and large intestines.

Left upper (LU)

Stomach, liver, pancreas, spleen, left kidney, left adrenal gland, portions of small and large intestines.

Left lower (LL)

Left ureter, left reproductive organs, portions of small and large intestines.