Rat Skeleton



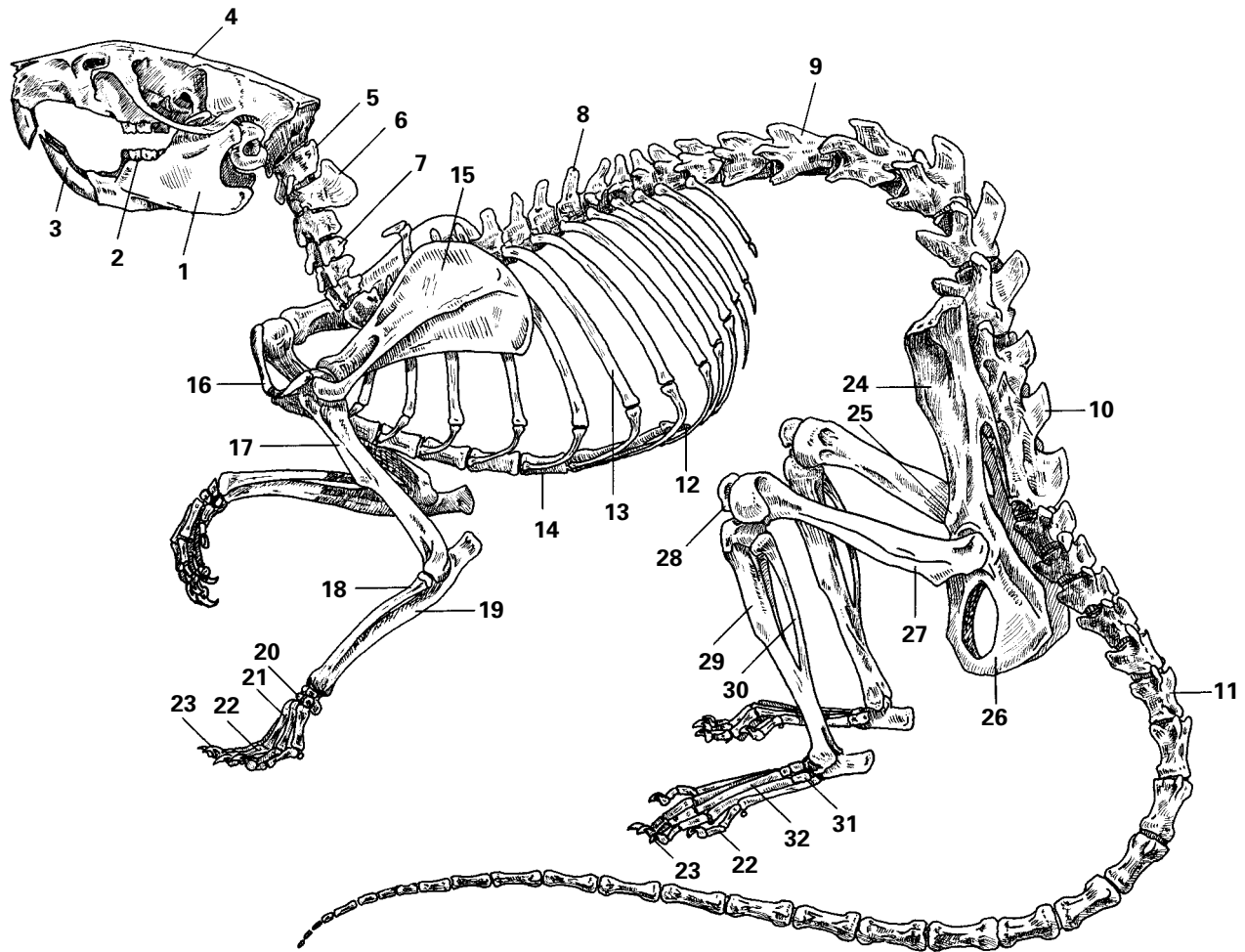

1. Mandible
2. Molar
3. Incisor
4. Skull
5. Atlas
6. Axis
7. Cervical vertebra (7)
8. Thoracic vertebra (13)
9. Lumbar vertebra (6)
10. Sacrum (3)
11. Caudal vertebra (28-30)
12. Xiphoid process
13. Rib (13)
14. Sternum
15. Scapula
16. Clavicle

17. Humerus
18. Radius
19. Ulna
20. Carpals
21. Metacarpals
22. Phalanges
23. Claw
24. Ilium
25. Pubis
26. Ischium
27. Femur
28. Patella
29. Tibia
30. Fibula
31. Tarsus
32. Metatarsus